## RESEARCH

**Open Access** 



# Control of anterior segment using an antero-posterior lingual sliding retraction system: a preliminary cone-beam CT study

Min Hwang<sup>1</sup>, Hyo-Won Ahn<sup>1</sup>, Soon-Yong Kwon<sup>1</sup>, Jeong-Ho Choi<sup>2</sup>, Seong-Hun Kim<sup>1\*</sup> and Gerald Nelson<sup>3</sup>

## Abstract

**Background:** This study was performed to evaluate the treatment effects of the antero-posterior lingual retractor (APLR), focusing on the 3-dimensional (3D) tooth movement of the maxillary anterior teeth and their alveolar bone levels.

**Methods:** En masse retraction was performed using either the C-lingual retractor (CLR, C-group, n = 9) or the antero-posterior lingual retractor (APLR, AP-group, n = 8). We evaluated 3D movement of the maxillary anterior teeth and alveolar bone levels, root length of the central incisors, long axes of the maxillary canines, and occlusal plane changes from CBCT images.

**Results:** After retraction, the central incisors were more significantly intruded and their root apex was more retracted in the AP-group. The long axis of the canine was well maintained in the AP-group. There were no differences in the steepness of occlusal plane and the incidence of alveolar bone loss or of root resorption during en masse retraction with the two retractors.

**Conclusions:** The clockwise bowing effect of the anterior segment was less with the APLR, which prevented unwanted canine movement.

Keywords: Lingual orthodontics, Torque, Intrusion, CBCT, Alveolus, TSADs

### Background

Lingual orthodontic appliances can be classified into either continuous or sectional appliances. The C-lingual retractor (CLR) is a type of sectional appliance, which involves splinting six anterior teeth together and retracting them as a single unit; this method avoids friction between the brackets and archwire and prevents round tripping [1]. In cases of extraction, retraction using a CLR with temporary skeletal anchorage devices (TSADs) has the advantages of esthetically favorable results and early soft tissue change [2, 3].

However, torque control can be more difficult with a CLR, resulting in excess overbite of the anterior teeth and a shallow overbite in the canine region [4]. Recent quantitative studies using cone-beam computed tomography(CBCT) showed that orthodontic treatment with

\* Correspondence: bravortho@gmail.com; bravortho@khu.ac.kr

<sup>1</sup>Department of Orthodontics, Graduate School, Kyung Hee University, #1 Hoegi-dong, Dongdaemun-gu, Seoul 130-701, Republic of Korea Full list of author information is available at the end of the article premolar extraction resulted in cortical perforation, root resorption, and bony dehiscence in the lingual area of the upper incisors [5, 6].

The use of an antero-posterior lingual retractor (APLR) has been proposed to compensate for these limitations of the CLR (Fig. 1a, b) [7, 8]. An APLR consists of a CLR that is attached to the lingual surface of the six maxillary anterior teeth, a splinted segment of the posterior teeth, lever arms, and a tube to create a path for a guide bar. Lever arms are attached to the anterior splinting segment and the path tube is attached to the posterior splinting segment. The 0.036" guide bar is connected to the middle part of each lever arm and passes through the path tube. The extended guide bar directs the sliding movement in the tube (Fig. 1c, d). In a previous study, the APLR produced a large amount of intrusion and retraction of the anterior teeth with alveolar bone remodeling in hyperdivergent Class II patients, and the alveolar bone volume on the pressure side was preserved [7]. Because this system has directional control, we hypothesized that it would



© The Author(s). 2018 **Open Access** This article is distributed under the terms of the Creative Commons Attribution 4.0 International License (http://creativecommons.org/licenses/by/4.0/), which permits unrestricted use, distribution, and reproduction in any medium, provided you give appropriate credit to the original author(s) and the source, provide a link to the Creative Commons license, and indicate if changes were made.

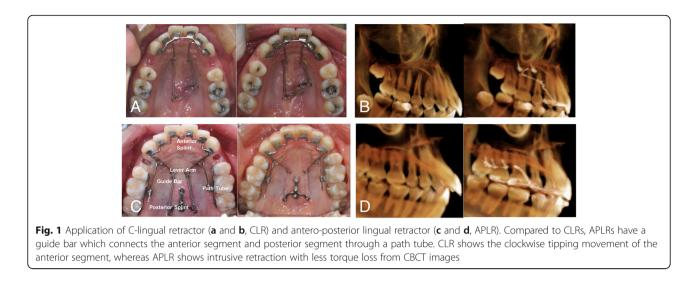

provide improved control over torque and angulation of the anterior segments and prevention of unwanted canine tipping.

The aim of this preliminary study was to compare the treatment effects between C-lingual retractor (CLR) and antero-posterior lingual retractor (APLR) focusing on the 3-dimensional (3D) tooth movement of the maxillary anterior teeth and their alveolar bone level using CBCT analysis.

#### Methods

The retrospective data in this study were obtained from 17 patients with anterior protrusion. This study was performed under approval of the Institutional Review Board (IRB, KHD-IRB-1404-2).

The inclusion criteria were as follows (Table 1): (1) ANB  $2^{\circ}-6^{\circ}$ , (2) FMA > 25°, (3) nongrowing patients, (4) arch length discrepancy < 3 mm, (5) four first premolar extraction required, and (6) the palatal TSADs were the sole

Table 1 Cephalometric variables of the samples before treatment

Variables	Control group $(n = 9)$		Experimental gro	<i>p</i> value	
	Mean	SD	Mean	SD	
Skeletal					
SNA (°)	80.22	3.69	79.37	3.05	0.615
SNB (°)	76.56	2.79	73.71	4.31	0.122
ANB (°)	3.56	1.96	5.67	2.14	0.051
PFH/AFH	0.62	0.02	0.60	0.03	0.105
SN to OP (°)	20.44	3.87	24.72	3.70	0.035
FMA (°)	29.17	3.90	33.95	6.38	0.078
SN to PP (°)	9.00	3.14	11.65	3.60	0.126
Dental					
IIA (°)	114.50	7.11	122.00	11.39	0.120
FH-U1 (°)	119.00	5.47	108.29	9.15	0.010
IMPA (°)	96.44	6.10	95.76	6.23	0.823
FMIA (°)	50.61	8.72	50.29	8.27	0.939
U1 to NA (mm)	8.67	3.10	6.01	2.14	0.060
U1 to NA (°)	28.89	8.03	18.85	8.12	0.022
L1 to NB (mm)	9.33	2.73	10.84	3.06	0.299
L1 to NB (°)	32.11	7.74	33.48	5.52	0.683
Soft tissue					
UL-E-line (mm)	2.17	1.62	3.39	2.01	0.185

source of anchorage. En masse retraction was performed using either the CLR (C-group n = 9; mean age 16.9 years; 8 females, 1 male) or the APLR (AP-group n = 8; mean age 20.2 years; 8 females). The period of retraction was 8.4 months (C-group) and 7.8 months (AP-group).

The CLR was soldered to six mesh pads and bonded to the palatal surface of the anterior teeth with a 0.9-mm stainless-steel-wire lever arm (Fig. 1a). The APLR also has 0.9-mm guide bars which extend to pass through the posterior guide tube (Fig. 1c). The guide tube is attached by solder to the posterior splinting assembly that is bonded to the lingual of the posterior teeth or is soldered to the lingual of the molar bands. The C-plate or miniscrews were used as the anchorage unit (Jin-Biomed Co., Bucheon, Korea). After extraction of the premolars, traction between the TSADs and the lingual retractor was applied with an elastomeric chain or NiTi springs, producing a force of 200g/side [9].

#### CBCT image acquisition and orientation

CBCT images were taken with 0.15 mm<sup>3</sup> voxel size at the pretreatment (T0) and post-retraction (T1) stages (Alphard-3030; Asahi-Roentgen; Kyoto, Japan) and analyzed by using the InVivoDental (Anatomage; San Jose, CA, USA) and On Demand 3D (CyberMed Inc.; Seoul, Korea) software programs. To set an identical reference point at the T0 and T1 stages, they were superimposed by maximizing mutual information (MI), and the maxillary sinus and palate was designated as the registration area because these anatomic structures do not change during orthodontic treatment. The 3D coordinate point orientation was performed as follows: The XY-plane was parallel to the Frankfurt horizontal plane (FH-plane; 3points: both orbitales and the right porion), the YZ-plane was parallel to the midsagittal plane (perpendicular to the FH-plane, including the Na-Ba-line), and the point of origin (0,0,0) was determined by the nasion point [10, 11]. In this study, movement of the maxillary teeth was evaluated by comparing the X, Y, and Z coordinates of the tip (CP) and root apex (RP) of the maxillary central incisors and canines and the mesiobuccal cusp of the maxillary first molars (Fig. 2b, Table 1).

# 3D changes of the maxillary anterior teeth, the long axis of the maxillary canine, and the occlusal plane

The 3D coordinates were X, transverse direction; Y, antero-posterior direction; and Z, vertical direction. Positive values indicate outward, backward, and upward displacement on the X, Y, and Z planes, respectively. The occlusal plane angle relative to the FH-plane, the long axis of the maxillary canines, and the distance between U3CP and occlusal plane were measured (Fig. 3). The occlusal plane is defined by three points: the cusp tip of the right central incisor and the mesiobuccal cusps of the maxillary first molar on both sides (Fig. 3a) [12].

# Alveolar bone levels and root length (RL) changes of the maxillary incisors

The right and left maxillary central incisors and adjacent alveolar bone were measured (Fig 4). The vertical alveolar bone level (VABL) was measured at the labial and palatal sides of the maxillary incisors from the cemento-enamel junction (CEJ) to the alveolar crest (Fig. 4b). The root length (RL) was measured from the incisors tip to the root apex (Fig. 4c) [5, 13].

#### Statistical analysis

The normality assumptions of all measured values using Shapiro-Wilk's test were satisfied. All statistical analyses were performed using SPSS-software (version 18.0; SPSS; Chicago, IL). The 3D changes of the maxillary teeth at T0 and T1 were analyzed by paired Student's t tests. An independent t test was performed to evaluate the difference between the C-group and

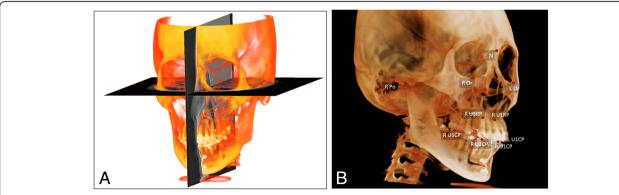

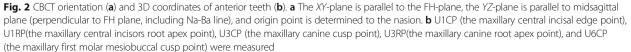

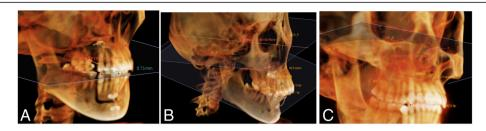

Fig. 3 Measurements on occlusal plane and maxillary canine changes. a Distance between occlusal plane and the U3CP. b. Occlusal plane angle to the FH-plane. c Long axis of the maxillary canine relative to the FH-plane

AP-group. The level of significance for all of the tests was set at p < 0.05.

#### Results

# 3D changes of the maxillary anterior teeth, the long axis of the maxillary canine, and the occlusal plane

The central incisors were significantly retracted in both groups (Table 2). The incisal tip of the central incisors was intruded only in the AP-group (U1CP $\Delta$ Z 1.99 mm, p < 0.001). Comparison between groups showed more intrusion of the cusp tips and root apices (p < 0.001 and p < 0.01, respectively, Table 2) with more retraction of the root apices (p < 0.05) of the central incisors in the AP-group. In the canine, there was significant difference between two groups only in the vertical change of the cusp tip (p < 0.05; Table 2). The changes in the occlusal plane angle relative to the FH-plane were smaller in the AP-group than in C-group (Table 3).

# Alveolar bone level and RL changes of the maxillary central incisors

Between the T0 and T1 stages, the labial alveolar bone levels were either maintained or increased, whereas the palatal alveolar bone levels significantly decreased in both groups (Table 3). Only the change in the labial side of the vertical alveolar bone level was significantly increased in the AP-group compared to C-group (p < 0.01, Table 3).

#### Discussion

In the present study, we found that use of the APLR compensated for the inherent limitations of anterior sectional retractors, such as the clockwise bowing effect of the anterior segment, canine tipping, and steepening of the occlusal plane [7, 14]. With respect to anteroposterior movement, the APLR induced more bodily movement of the anterior teeth because it had biomechanical properties similar to a continuous arch with a posterior segment (Fig. 1c, d). The guide bar controlled and directed retraction vectors to achieve bodily retraction of the anterior segments. When the anterior teeth were retracted using the CLR, tipping and intrusion of the maxillary canines were observed [14].

With respect to vertical movement, the APLR resulted in full arch intrusion of the maxillary central incisors, canines, and first molars, which resulted in a maintained or flattened occlusal plane. When the intrusive retraction force is applied, the kinetic energy from the guide bar also causes molar intrusion [15]. By contrast, the CLR showed a smaller amount of intrusion of the

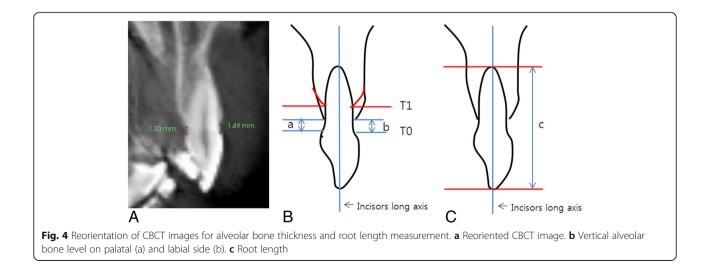

Variables	C-group (r	C-group ( <i>n</i> = 18)			p value	AP-group ( $n = 16$ )			p value	
	TO	SD	T1	SD		TO	SD	T1	SD	
Three-dimensior	nal tooth move	ment								
Maxillary cent	ral incisors									
U1CP X'	4.94	1.78	4.79	1.81	0.383	4.71	1.92	4.58	1.79	0.563
U1CP Y	- 9.36	3.51	- 5.34	3.36	0.000***	- 7.64	5.34	- 3.83	4.26	0.000***
U1CP Z	- 80.57	2.39	- 80.37	2.45	0.188	- 85.37	4.35	- 83.38	3.87	0.000***
U1RP X'	3.20	0.99	3.21	1.29	0.917	3.73	1.83	3.83	1.56	0.393
U1RP Y	1.59	3.84	2.53	3.34	0.012*	- 0.47	3.29	1.44	3.36	0.000***
U1RP <i>Z</i>	- 60.17	2.23	- 59.21	2.58	0.000***	- 63.37	3.78	- 61.61	3.64	0.000***
Maxillary cani	nes									
U3CP X'	17.74	1.85	17.85	1.77	0.510	17.57	2.12	17.91	1.88	0.221
U3CP Y	0.65	3.82	4.45	3.99	0.000***	1.50	5.05	5.20	4.48	0.000***
U3CP <i>Z</i>	- 79.42	2.13	- 77.95	2.23	0.000***	- 83.53	3.67	- 81.51	3.59	0.000***
U3RP X	13.43	1.77	13.59	1.72	0.270	14.70	1.47	15.14	1.51	0.053
U3RP Y	6.59	3.30	7.71	2.63	0.000***	5.48	2.94	6.34	3.22	0.017*
U3RP Z	- 54.77	1.76	- 52.81	1.71	0.000***	- 58.65	3.80	- 56.56	4.17	0.000***
Maxillary first	molars									
U6CP X'	26.54	1.81	25.76	1.85	0.002**	25.72	2.07	26.72	2.05	0.747
U6CP Y	21.54	3.59	20.08	3.12	0.000***	19.88	4.52	19.43	4.30	0.261
U6CP Z	- 74.54	2.15	- 75.19	2.14	0.000***	- 79.46	2.83	- 78.47	2.71	0.004**
Alveolar bone le	evel									
VABLI	1.29	0.29	1.36	0.25	0.186	1.70	0.59	1.38	0.61	0.007**
VABLp	1.37	0.28	3.74	2.56	0.001**	1.46	0.47	3.01	1.22	0.000***
Root resorption										
$\Delta$ RL	23.62	1.28	22.96	1.59	0.003**	23.55	0.97	22.85	1.30	0.000***

Table 2 Comparison of the changes in CBCT variables between T0 and T1 in each group

Paired t test was performed. The points of #11, 13, and 16 (right sides) were reflected over the X-axis (U1CP X', U3CP X', U6CP X', respectively); mirror transformation of X-axis. At any point, therefore, outward displacement had a positive value and inward displacement had a negative value

*SD* standard deviation, *Group 1 C-lingual retractor group* C-group, *antero-posterior lingual retractor group* AP-group, *U1CP* the maxillary central incisors cusp tip point, *U1RP* the maxillary central incisors root apex point, *U3CP* the maxillary canines cusp tip point, *U3RP* the maxillary canines root apex point, *U6CP* the maxillary mesiobuccal cusp tip point, *X'* transverse direction (left: +, right: +), *Y* antero-posterior direction (mesial: –, distal: +), *Z* vertical direction (upward: +, downward: –), *VABLI* vertical alveolar bone level on labial side (distance from CEJ to alveolar crest), *VABLp* vertical alveolar bone level on palatal side, *RL* root length (distance from incisor tip to root apex point)

\**p* < 0.05; \*\**p* < 0.01; \*\*\**p* < 0.001

incisors due to the clockwise vertical bowing of the anterior segment. For treatment of a hyperdivergent patient with a gummy smile, the APLR would be an effective treatment option, requiring palatal TSADs to provide intrusion and retraction to the full maxillary dentition [7].

The main advantage of the APLR is to eliminate the side effects of the CLR and the additional treatment to correct the side effects. This advantage is due to the heavy guide arm that is controlled by the path tube. Another important finding was that favorable alveolar bone response was shown using the lingual retractors, regardless of their types, because they splinted the anterior teeth together. Although the tendency of alveolar bone loss on the palatal side was similar to previous studies [5, 16], the amount of vertical bone loss was much smaller than that of conventional appliances. Ahn et al. [5] also reported that the alveolar bone area increased at the middle level of maxillary incisors on the labial side and decreased in all maxillary incisors on the palatal side.

Recent developments in 3D software programs enable accurate visualization and superimposition of volumes and slices [17, 18]. However, these methods require landmark registration, which can incorporate observerdependent errors [18]. Kim et al. [19] used this method to obtain geometric information from one software program and then applied it to another, expanding the procedure to include volume and slice-imaging data while refining the algorithm and user interfaces. This method

 Table 3 Comparison of the changes in CBCT variables between the C-group and AP-group

Variables	C-group ( <i>n</i> = 18	3)	AP-group ( $n = 1$		
	Mean	SD	Mean	SD	p value
Three-dimensional tooth movement	t				
Maxillary central incisors					
U1CP ΔΧ'	- 0.16	0.74	- 0.09	0.83	.9291
U1CP $\Delta Y$	4.02	1.07	3.81	1.44	.6515
U1CP $\Delta Z$	0.20	0.62	1.99	0.69	.0000***
U1RP <b>Δ</b> Χ'	0.02	0.78	0.11	0.46	.7123
U1RP $\Delta Y$	0.94	1.41	1.91	1.01	.0364*
U1RP $\Delta Z$	0.96	0.93	1.76	0.57	.006**
Maxillary canines					
U3CP ΔΧ'	0.11	0.70	0.34	1.06	.4759
U3CP $\Delta Y$	3.80	1.11	3.70	1.23	.7913
U3CP $\Delta Z$	1.46	0.71	2.02	0.84	.0436**
U3RP $\Delta X'$	0.17	0.62	0.45	0.85	.2801
U3RP $\Delta Y$	1.12	1.42	0.87	1.30	.5976
U3RP $\Delta Z$	1.97	0.94	2.09	1.58	.7782
Maxillary first molars					
U6CP ΔΧ'	- 0.78	0.93	- 0.09	1.10	.0663
U6CP $\Delta Y$	- 1.46	0.90	- 0.45	1.44	.0212*
U6CP $\Delta Z$	- 0.65	0.55	0.99	1.05	.0000***
Occlusal plane and canine evaluatio	n				
$\Delta  ext{OP-FH}$ plane (°)	0.62	1.49	- 0.19	2.69	0.446
$\Delta$ FH to U3 long axis (°)	5.61	3.23	3.20	2.44	0.020*
$\Delta \text{OP}$ to U3 cusp tip (mm)	0.15	0.65	- 0.21	0.56	0.093
Alveolar bone level					
ΔVABLI	0.071	0.22	- 0.32	0.42	0.003**
ΔVALBp	2.37	2.51	1.55	1.02	0.783
Root resorption					
ΔRL	- 0.8	0.68	- 0.7	0.59	0.692

Independent t test was performed

*SD* standard deviation,  $\Delta X^i$  change of *X*-axis (outward movement: +, inward movement: –),  $\Delta Y$  change of *Y*-axis (distal movement: +, mesial movement: –),  $\Delta Z$  change of *Z*-axis (upward movement: +, downward movement: –),  $\Delta OP$ -*FH plane* occlusal plane angle to FH plane,  $\Delta FH$  to *U3 long axis* FH plane angle to the long axis of the maxillary canines,  $\Delta OP$  to *U3 cusp tip* distance between the cusp tip of maxillary canines and occlusal plane,  $\Delta VABLI$  change of vertical alveolar bone level on labial side,  $\Delta VALBp$  change of vertical alveolar bone level on palatal side,  $\Delta RL$  change of root length \*p < 0.05; \*\*p < 0.01; \*\*\*p < 0.001

has greatly improved the accuracy of superimposed CBCT data.

Although our sample size was increased by pooling the variables of the right and left sides, it was nonetheless small. In addition, even though both retractors are composed of thick (0.9 mm) stainless steel wires, the lever arm and guide bar could be deflected during retraction, making accurate force application and location of the force vector difficult. Therefore, a modified APLR is proposed, in which the lever arms of both sides are connected to prevent deflection and a trans-palatal arch is added to link the posterior segments [20]. Furthermore, the difference between the angles of the position of the guide bar and tube as well as correlations between tube height and anterior and posterior intrusion should be considered in future studies.

#### Conclusions

The study shows that the APLR produced bodily movement and significant intrusion of the anterior teeth was achieved. Some intrusion of posterior teeth was noted. Two retractors did not show different incidence of alveolar bone loss or of root resorption during en masse retraction. The APLR protocol is a good option for the patient who needs intrusion and retraction of the maxillary anterior teeth with good control of the occlusal plane.

#### Acknowledgements

The authors want to show thanks to Drs Su-Jung Kim and Nur Serife Iskenderoglu, Department of Orthodontics, Graduate School, Kyung Hee University School of Dentistry, for their support during manuscript preparation.

#### Funding

There is no supported funding.

#### Availability of data and materials

We will include an "Availability of data and materials" section.

#### Authors' contributions

SHK conceived, designed, and financially supported the present project. HM performed the material preparation and measurement. AHW and CJH performed 3D CBCT superimposition and analysis. KSY designed A-P lingual retractor and biomechanics decision. NG thoroughly checked and revised this manuscript. HM and AHW wrote the manuscript with discussions and improvements from all authors. All authors read and approved the final manuscript.

#### Ethics approval and consent to participate

This retrospective CBCT study was performed under approval of the Institutional Review Board (IRB) of Kyung Hee University Dental Hospital (IRB no.: KHD IRB 1404-2).

#### **Consent for publication**

Written informed consent was obtained from the patient for the publication of this report and any accompanying images.

#### **Competing interests**

The authors declare that they have no competing interests.

#### **Publisher's Note**

Springer Nature remains neutral with regard to jurisdictional claims in published maps and institutional affiliations.

#### Author details

 <sup>1</sup>Department of Orthodontics, Graduate School, Kyung Hee University, #1 Hoegi-dong, Dongdaemun-gu, Seoul 130-701, Republic of Korea.
 <sup>2</sup>Department of Orthodontics, School of Dentistry, Seoul National University, Seoul, South Korea.
 <sup>3</sup>Division of Orthodontics, Department of Orofacial Science, University of California San Francisco, San Francisco, CA, USA.

#### Received: 4 August 2017 Accepted: 26 December 2017 Published online: 15 January 2018

#### References

- Kim JS, Kim SH, Kook YA, Chung KR, Nelson G. Analysis of lingual en masse retraction combining a C-lingual retractor and a palatal plate. Angle Orthod. 2011;81:662–9.
- Mo SS, Kim SH, Sung SJ, Chung KR, Chun YS, Kook YA, Nelson G. Torque control during lingual anterior retraction without posterior appliances. Korean J Orthod. 2013;43:3–14.
- Solem RC, Marasco R, Guiterrez-Pulido L, Nielsen I, Kim SH, Nelson G. Threedimensional soft-tissue and hard-tissue changes in the treatment of bimaxillary protrusion. Am J Orthod Dentofac Orthop. 2013;144:218–28.
- Romano R. Concepts on control of the anterior teeth using the lingual appliance. Semin Orthod. 2006;12:178–85.
- Ahn HW, Moon SC, Baek SH. Morphometric evaluation of changes in the alveolar bone and roots of the maxillary anterior teeth before and after en masse retraction using cone-beam computed tomography. Angle Orthod. 2013;83:212–21.
- Simten S, BS, Bn H, Semra C, Macit A. Changes in alveolar bone thickness due to retraction of anterior teeth. Am J Orthod Dentofac Orthop 2002;122:15-26.
- Kwon SY, Ahn HW, Kim SH, Park YG, Chung KR, Paik CH, Nelson G. Anteroposterior lingual sliding retraction system for orthodontic correction of hyperdivergent class II protrusion. Head Face Med. 2014;5(10):22.
- 8. Kwon SY, Kim Y, Ahn HW, Kim KB, Chung KR, Kim Sunny SH. Computeraided designing and manufacturing of lingual fixed orthodontic appliance

Page 7 of 7

using 2D/3D registration software and rapid prototyping. Int J Dent. 2014; 2014:164164.

- Kojima Y, Fukui H. Numeric simulations of en-masse space closure with sliding mechanics. Am J Orthod Dentofac Orthop. 2010;138:702.e1–6.
- Cevidanes L, Oliveira AE, Motta A, Phillips C, Burke B, Tyndall D. Head orientation in CBCT-generated cephalograms. Angle Orthod. 2009;79:971–7.
- 11. Lee JK, Jung PK, Moon CH. Three-dimensional cone beam computed tomographic image reorientation using soft tissues as reference for facial asymmetry diagnosis. Angle Orthod. 2014;84:38–47.
- Liang W, Rong Q, Lin J, Xu B. Torque control of the maxillary incisors in lingual and labial orthodontics: a 3-dimensional finite element analysis. Am J Orthod Dentofac Orthop. 2009;135:316–22.
- Kook YA, Kim G, Kim Y. Comparison of alveolar bone loss around incisors in normal occlusion samples and surgical skeletal class III patients. Angle Orthod. 2012;82:645–52.
- Chung KR, Kook YA, Kim SH, Mo SS, Jung JA. Class II malocclusion treated by combining a lingual retractor and a palatal plate. Am J Orthod Dentofac Orthop. 2008;133:112–23.
- Lee EH, HS Y, Lee KJ, Park YC. Three dimensional finite element analysis of continuous and segmented arches with use of orthodontic miniscrews. Korean J Orthod. 2011;41:237–54.
- Jee JH, Ahn HW, Seo KW, Kim SH, Kook YA, Chung KR, Nelson G. En-masse retraction with a preformed nickel-titanium and stainless steel archwire assembly and temporary skeletal anchorage devices without posterior bonding. Korean J Orthod. 2014;44:236–45.
- 17. Choi JH, Mah J. A new method for superimposition of CBCT volumes. J Clin Orthod. 2010;44:303–12.
- Cevidanes LH, Cevidanes LH, Styner MA, Proffit WR. Image analysis and superimposition of 3-dimensional cone-beam computed tomography models. Am J Orthod Dentofac Orthop. 2006;129:611–8.
- Kim SH, Choi JH, Chung KR, Nelson G. Do sand blasted with large grit and acid etched surface treated mini-implants remain stationary under orthodontic forces? Angle Orthod. 2012;82:304–12.
- Seo KW, Kwon SY, Kim KA, Park KH, Kim SH, Ahn HW, Nelson G. Displacement pattern of the anterior segment using antero-posterior lingual retractor combined with a palatal plate. Korean J Orthod. 2015;45:289–98.

## Submit your manuscript to a SpringerOpen<sup></sup>⁰ journal and benefit from:

- Convenient online submission
- Rigorous peer review
- Open access: articles freely available online
- High visibility within the field
- Retaining the copyright to your article

#### Submit your next manuscript at > springeropen.com